SMT DR GIRIJA

09/02/2024 15:45:12

76 Years

Female

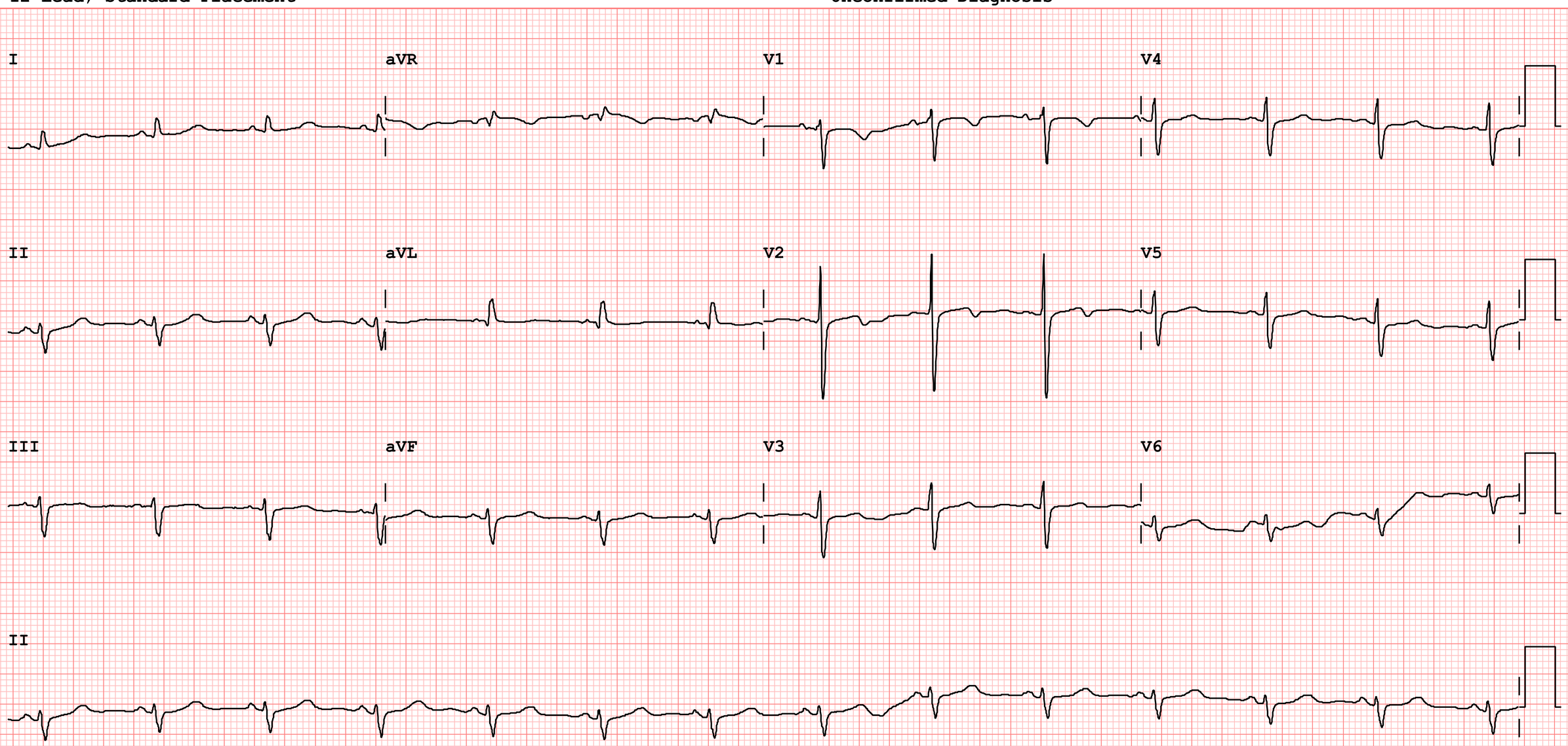
SRINIVASA HEART CENTRE,HNK,WGL.

Rate	82	. SINUS RHYTHM	normal P axis, V-rate 50- 99
RR	732	. LEFT ANTERIOR FASCICULAR BLOCK	axis(240,-40), init forces inf
PR	128	. ABNORMAL R-WAVE PROGRESSION, LATE TRANSITION	QRS area<0 in V5/V6
QRSD	89		
QT	389		
QTcB	455		
QTcF	432		
--AXIS--			
P	46		
QRS	-60		
T	55		

- ABNORMAL ECG -

12 Lead; Standard Placement

Unconfirmed Diagnosis



Device:

Speed: 25 mm/sec

Limb: 10 mm/mV

Chest: 10.0 mm/mV

F 60~ 0.15-150 Hz

100B CL

P?